# Female Reproductive System

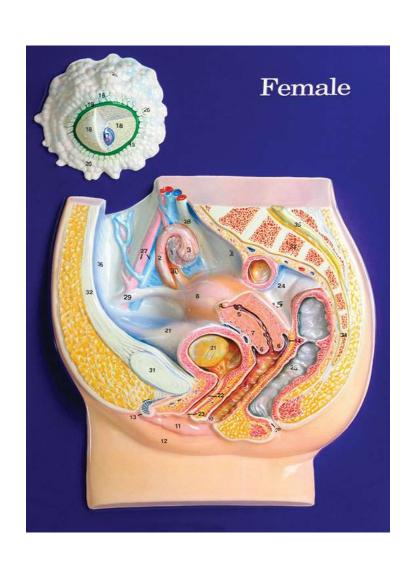

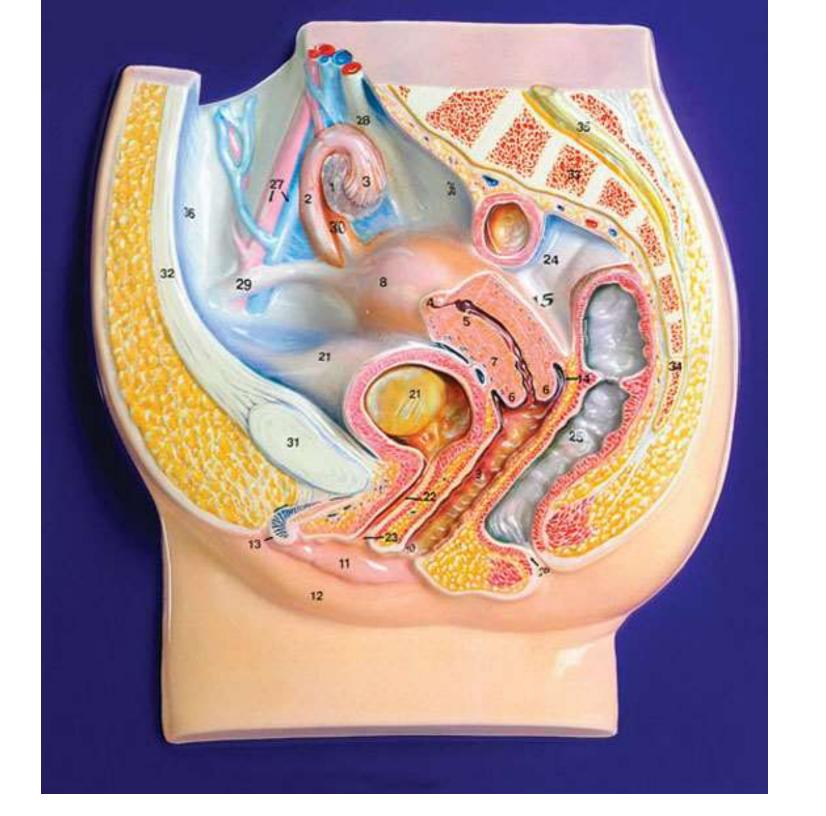

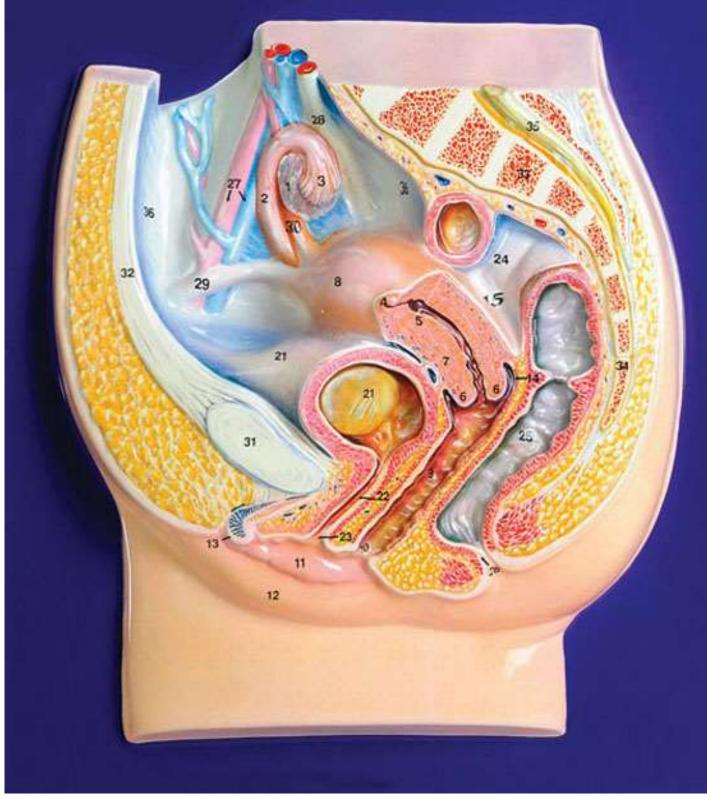

## KEY

# Organs and structures primarily associated with reproduction

- 1. Ovary (one of two in body)
- 2. Fallopian tube (one of two in body)
- 3. Fimbria of the Fallopian tube
- 4. Juncture of lefthand Fallopian tube with uterus
- 5. Uterus, partly sectioned
- 6. Cervix or neck of the uterus
- 7. Isthmus of the uterus
- 8. Fundus of the uterus
- 9. Vagina
- 10. Vaginal opening or orifice
- 11. Labium minus (lesser lip of vulva)
- 12. Labium majus (greater lip of vulva)
- 13. Clitoris
- 14. Fornix of the uterus
- 15. Recto-uterine pouch of peritoneum

#### The ovum

- 16. Entire mature ovum
- 17. Nucleus
- 18. Cytoplasm of ovum
- 19. Zona pellucida
- 20. Granulosal cells of corona radiata

### Other pelvic organs and structures

- 21. Urinary bladder
- 22. Urethra
- 23. Urethral opening or orifice
- 24. Colon (sigmoid)
- 25. Rectum
- 26. Anus
- 27. External iliac artery and vein
- 28. Hypogastric artery
- 29. Round ligament (sacro-uterine)
- 30. Ovarian ligament
- 31. Pubic symphysis
- 32. Linea alba (ligament/fascia between rectus abdominalis muscle)
- 33. Sacrum (vertebral bones)
- 34. Coccyx bone
- 35. Cauda equina (sacral nerve bundle)
- 36. Peritoneal cavity